Liposuction

Before // After

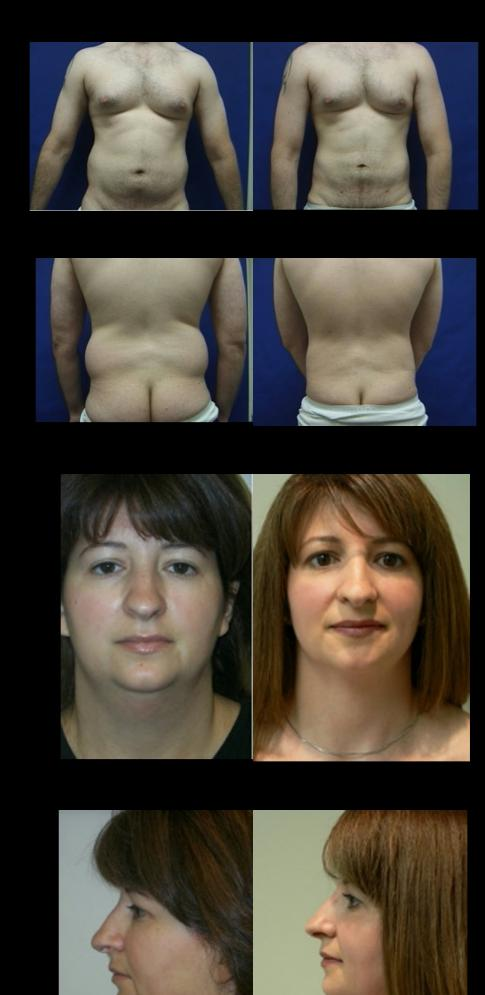

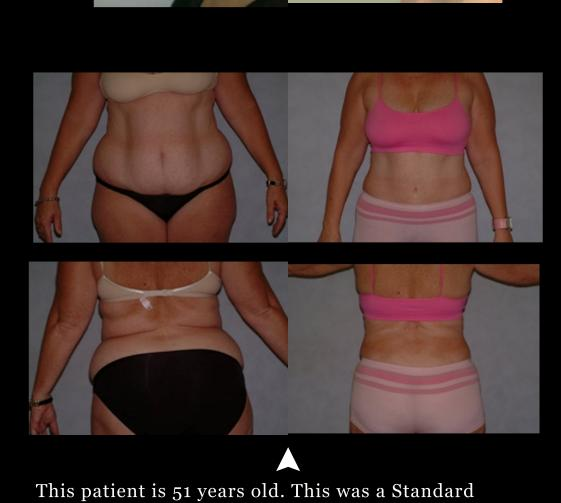

After photos for this patient were taken one years postoperatively.

liposuction procedure with 4500 cc's of fat resected.

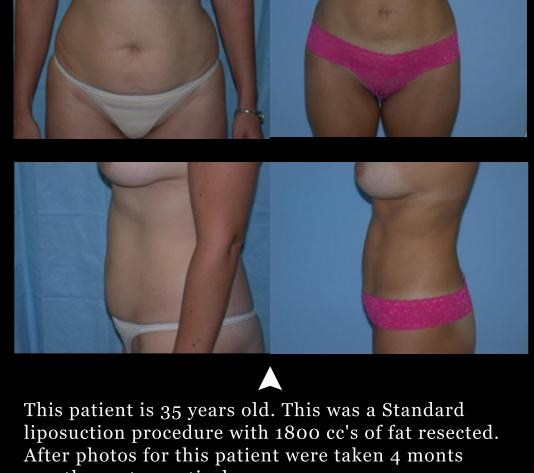

months postoperatively.

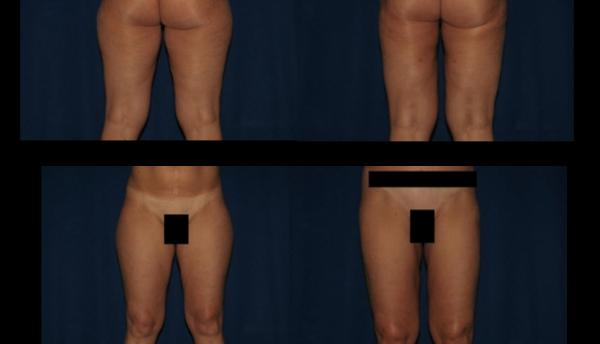

This patient is 47 years old. This was an Internal Ultrasound liposuction procedure with 2800 cc's of fat resected. After photos for this patient were taken

2 months postoperatively.